



# Management of multiple odontogenic keratocysts associated with nevoid basal cell carcinoma syndrome: a case report of 11-year follow-up

Hoon-Min Kim, Se-Jeong Lim, Yeong-Cheol Cho, Iel-Yong Sung, Jang-Ho Son

Department of Oral and Maxillofacial Surgery, Ulsan University Hospital, University of Ulsan College of Medicine, Ulsan, Korea

**Abstract** (J Korean Assoc Oral Maxillofac Surg 2022;48:386-389)

Multiple odontogenic keratocysts (OKC) are a distinguishing feature of nevoid basal cell carcinoma syndrome (NBCCS). Owing to the high recurrence rate of syndromes associated OKCs, complete surgical resection is generally recommended as a definitive treatment. Herein, we report the management of multiple OKCs with marsupialization followed by excision with peripheral osteotomy in an NBCCS patient. We then discuss lesion progression over 11 years of annual follow-ups.

**Key words:** Odontogenic cysts, Decompression, Recurrence

[paper submitted 2021. 10. 6 / accepted 2021. 11. 15]

## I. Introduction

In 1894, nevoid basal cell carcinoma syndrome (NBCCS), also known as Gorlin-Goltz syndrome or basal cell nevus syndrome, was first introduced by Jarisch<sup>1</sup>. NBCCS is an autosomal dominant disorder caused by a PTCH1 gene mutation located on the 9q22.3-q31 chromosome<sup>1</sup>. This syndrome is characterized by basal cell nevus, odontogenic keratocysts (OKCs), cerebral calcification, and palmar and/or plantar pits. In addition, any of the following features may occur: oro-maxillofacial congenital malformations including cleft lip or palate, frontal and parietal protrusion, or hypertelorism; skeletal abnormalities; ovarian fibroma; or medulloblastoma<sup>2</sup>. The prevalence rate of NBCCS is 1:60,000, varies by age, and lacks sex predilection<sup>3,4</sup>. Basal cell carcinoma is found in 50%-97% of NBCCS patients, with some variation depending on race.

OKCs are the most common characteristic finding of

NBCCS, occurring 65%-100% of NBCCS patients<sup>5</sup>. Clinically, they are invasive, grow rapidly, and tend to recur after surgical treatment. Basal epithelial cells exhibit increased cleavage and can potentially cause recurrence of OKC along with daughter hair follicles on the cyst wall. Spread to the mandible is more common than to the maxilla and occurs mainly in the posterior area of the mandible. The recurrence rate is 30% to 60%, and may vary depending on the surgical method used<sup>6</sup>.

The management of OKC can be generally classified into conservative or invasive treatment. Conservative treatment includes simple enucleation with or without curettage, or marsupialization and decompression followed by enucleation. Invasive treatment, which involves resection or complete removal of the lesion with peripheral osteotomy, is preferred in OKC with NBCCS, because of the clinically fast-growing or multi-locular intra-osseous lesions that can recur after marsupialization and curettage<sup>7</sup>. Whatever method is chosen, the goals of management are to successfully eliminate the potential for recurrence and minimizing the morbidity.

In this case report, we present our 11-year clinical follow-up experience with multiple OKCs in NBCCS managed by two-stage treatment, marsupialization and later surgical excision with peripheral osteotomy and marginal mandibulectomy.

---

### Jang-Ho Son

Department of Oral and Maxillofacial Surgery, Ulsan University Hospital, 877 Bangeojinsunhwando-ro, Dong-gu, Ulsan 44033, Korea

TEL: +82-52-250-7230

E-mail: [ribosome@hanmail.net](mailto:ribosome@hanmail.net)

ORCID: <https://orcid.org/0000-0002-9681-3561>

© This is an open-access article distributed under the terms of the Creative Commons Attribution Non-Commercial License (<http://creativecommons.org/licenses/by-nc/4.0/>), which permits unrestricted non-commercial use, distribution, and reproduction in any medium, provided the original work is properly cited.

Copyright © 2022 The Korean Association of Oral and Maxillofacial Surgeons.



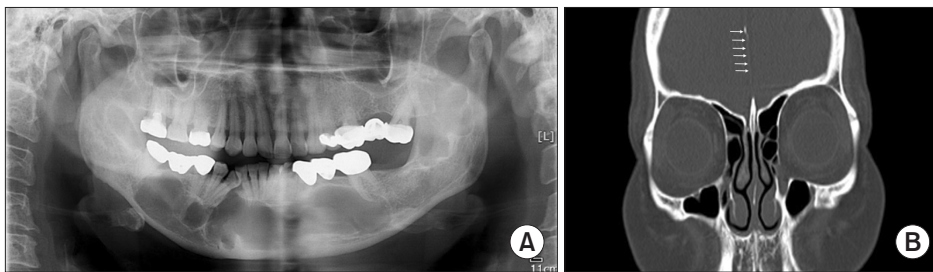

**Fig. 1.** Radiographs of multiple cystic lesions in the mandible (A) and falx cerebral calcification (B; arrows).

*Hoon-Min Kim et al: Management of multiple odontogenic keratocysts associated with nevoid basal cell carcinoma syndrome: a case report of 11-year follow-up. J Korean Assoc Oral Maxillofac Surg 2022*



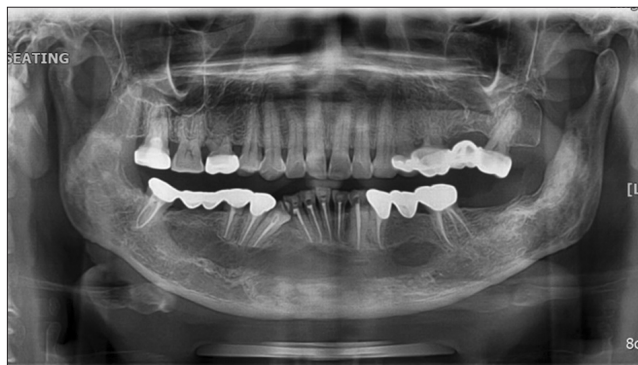

**Fig. 2.** Panoramic radiograph 6 months after definitive surgery.  
*Hoon-Min Kim et al: Management of multiple odontogenic keratocysts associated with nevoid basal cell carcinoma syndrome: a case report of 11-year follow-up. J Korean Assoc Oral Maxillofac Surg 2022*



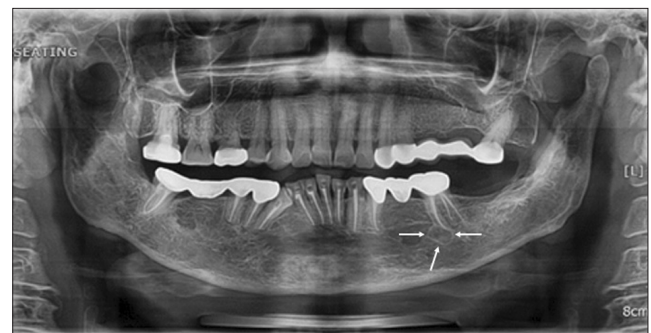

**Fig. 3.** A recurrent lesion in the left posterior region of mandible 8 years after definitive surgery, which was removed by simple excision. The arrows indicate the lesion.

*Hoon-Min Kim et al: Management of multiple odontogenic keratocysts associated with nevoid basal cell carcinoma syndrome: a case report of 11-year follow-up. J Korean Assoc Oral Maxillofac Surg 2022*

## II. Case Report

A 52-year-old female was referred to the Department of Oral and Maxillofacial Surgery at Ulsan University Hospital from a local dental clinic in 2009 due to multiple mandibular uni- and multi-cystic lesions. The patient had hypertelorism and a history of multiple surgeries for nevoid basal cell carcinomas on the face 2 years prior. Radiographs revealed multiple cystic lesions involving the mandibular symphysis, the right and left body of mandible, and left ramus regions.(Fig. 1. A) Falx cerebral calcification was also observed on computed tomographic (CT) scan.(Fig. 1. B)

Under a tentative diagnosis of OKC, the treatment plan included marsupialization followed by surgical excision to preserve both inferior alveolar nerves. Multiple openings were created and biopsy specimens were obtained from the opening sites. All specimens were sent for histopathological examination. For multi-cystic lesions, a single cystic lesion was created by perforating the septa, or multiple opening windows were created with the utmost care to preserve the inferior dental nerves. The examination findings of the biopsy specimens were consistent with the features of OKC, and a definitive diagnosis of NBCCS was reached according to the diagnostic criteria.

Clinical and radiographic examinations were carried out at 1-month intervals until the second surgery. Approximately one year later, cystic cavities were stable and the likelihood of damage to the inferior alveolar nerves was unlikely. The definitive second-stage surgery, which included surgical excision with peripheral ostectomy and marginal mandibulectomy on the left ramal region, was performed to eliminate residual pathological tissues.(Fig. 2)

After the definitive surgery, clinical and radiographic examinations were recommended every 6 months for at least 3 years, and every year thereafter because of the high recurrence rate of OKC in the NBCCS and the increased risk of developing new lesions in the future.

At the 8-year follow-up visit after surgical excision, a new lesion was observed in the mandibular left body region and excised under local anesthesia.(Fig. 3) Recurrence was presumed due to the high recurrence rate. Close follow-up, every 6 months during the first 2 years after treatment and once a year after that, was maintained thereafter and there was no sign of recurrence up until the last visit.(Fig. 4)



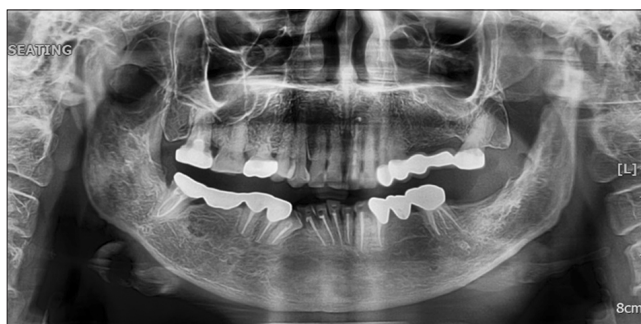

**Fig. 4.** Panoramic radiograph taken 11 years after initial presentation.

Hoon-Min Kim et al: Management of multiple odontogenic keratocysts associated with nevoid basal cell carcinoma syndrome: a case report of 11-year follow-up. *J Korean Assoc Oral Maxillofac Surg* 2022

### III. Discussion

The diagnostic criteria for NBCCS were introduced by Evans et al.<sup>8</sup> in 1993 and then modified by Kimonis et al.<sup>9</sup> in 1997. The diagnostic criteria for NBCCS established by Evans et al.<sup>8</sup> were based on clinical and radiological findings, and a diagnosis is made when either two out of the five major criteria are satisfied or when one major criterion and two minor criteria are satisfied. Major diagnostic criteria include the following features: (1) Basal cell carcinoma; (2) OKC; (3) family history; and (4) plantar or palmar pits. Minor criteria are as follows: (1) Skeletal abnormality; (2) ovarian fibroma; (3) medulloblastoma; (4) macrocephaly; and (5) lymphomesenteric cyst. The patient in the present case had a history of surgery for basal cell carcinoma, hypertelorism, and multiple OKCs. CT examination revealed falx cerebri calcification. She was diagnosed with NBCCS, based on the identification of two major diagnostic criteria and one minor diagnostic criterion.

The major feature of OKC is its high recurrence rate, ranging from 0% to 62%<sup>10</sup>. The recurrence rate of OKC in patients with NBCCS was higher than that of OKC regardless of NBCCS. Manfredi et al.<sup>11</sup> stated that the recurrence rate of OKC associated with NBCCS can reach up to 60%. When comparing sporadic OKC and syndromic OKC, syndromic OKC showed higher recurrence rates after both cyst enucleation and marsupialization. The recurrence rate of sporadic cysts was 17.6% after cyst enucleation and 22.2% after combination enucleation and marsupialization, while the recurrence rates of syndromic cysts were 25% and 68.8%, respectively<sup>7</sup>.

Cyst enucleation is the primary treatment for OKC; however, depending on the size of the OKC or location, enucleation

may be performed after decompression. An aggressive surgical approach includes initial removal of all lesions; however, treatment with marsupialization and later enucleation with peripheral ostectomy allows for a less invasive approach, avoiding extensive damage. The major advantage of the two-stage procedure is preservation of the anatomical structures, bone, and teeth that are in close proximity to OKCs, particularly for multiple OKCs. However, Myoung et al.<sup>10</sup> reported that patients with syndromic OKCs who underwent peripheral ostectomy with a 2- to 3-mm safety margin showed a recurrence rate of 47.6%.

Regarding the follow-up period, Chapelle et al.<sup>12</sup> concluded that annual follow-up during the 5 years after removal of OKC was desirable because most recurrences appeared within this time period. However, Stoeltinga<sup>13</sup> recommended every 2 years for a period of at least 25 years. Nevertheless, the 25-year long-term follow-up period proposed by Stoeltinga<sup>13</sup> cannot completely avoid recurrence because recurrence can occur over a long period of time. Thus, the exact recurrence period cannot be specified. The recurrence rate after removal of OKCs may vary depending on the research setting<sup>14</sup>. Therefore, we should expect the possibility of OKC recurrence at any time and perform regular follow-up, especially in syndromic OKCs.

In this case, considering the wide area of involvement in the mandible by multiple OKCs, marsupialization was performed first to preserve both the inferior alveolar nerves and the involved teeth. Subsequently, additional procedures were performed, including surgical excision with peripheral ostectomy and marginal mandibulectomy for complete removal of the residual lesions, and the patient was followed annually. Although the lesion recurred after 8 years, simple excision was successfully performed under local anesthesia because of early detection. Considering the high recurrence rate of OKCs associated with NBCCS<sup>13</sup>, the safety margin of more than 2-3 mm that is typically recommended in routine peripheral ostectomy procedures should be maintained. Lastly, regular long-term follow-up is essential because of the high associated recurrence rate.

### ORCID

Hoon-Min Kim, <https://orcid.org/0000-0003-2320-3137>  
 Se-Jeong Lim, <https://orcid.org/0000-0002-6423-9200>  
 Yeong-Cheol Cho, <https://orcid.org/0000-0003-3891-218X>  
 Iel-Yong Sung, <https://orcid.org/0000-0002-9235-971X>  
 Jang-Ho Son, <https://orcid.org/0000-0002-9681-3561>

## Authors' Contributions

H.M.K. was responsible for data collection and figure preparation, and drafted the manuscript. S.J.L., Y.C.C., and I.Y.S. reviewed the manuscript. J.H.S. has conceived and drafted the manuscript. All authors have read and approved the final manuscript.

## Conflict of Interest

No potential conflict of interest relevant to this article was reported.

## References

- Jarisch. Zur lehre von den hautgeschwülsten. Arch Dermat Syph 1894;28:163-222. German. <https://doi.org/10.1007/BF01843725>
- Bakaeen G, Rajab LD, Sawair FA, Hamdan MA, Dallal ND. Nevoid basal cell carcinoma syndrome: a review of the literature and a report of a case. Int J Paediatr Dent 2004;14:279-87. <https://doi.org/10.1111/j.1365-263X.2004.00560.x>
- Gorlin RJ. Nevoid basal cell carcinoma (Gorlin) syndrome: unanswered issues. J Lab Clin Med 1999;134:551-2. [https://doi.org/10.1016/s0022-2143\(99\)90092-6](https://doi.org/10.1016/s0022-2143(99)90092-6)
- Kakarantza-Angelopoulou E, Nicolatou O. Odontogenic keratocysts: clinicopathologic study of 87 cases. J Oral Maxillofac Surg 1990;48:593-9; discussion 599-600. [https://doi.org/10.1016/s0278-2391\(10\)80472-0](https://doi.org/10.1016/s0278-2391(10)80472-0)
- Littler BO. Gorlin's syndrome and the heart. Br J Oral Surg 1979;17:135-46. [https://doi.org/10.1016/s0007-117x\(79\)80041-4](https://doi.org/10.1016/s0007-117x(79)80041-4)
- Vedtofte P, Praetorius F. Recurrence of the odontogenic keratocyst in relation to clinical and histological features. A 20-year follow-up study of 72 patients. Int J Oral Surg 1979;8:412-20. [https://doi.org/10.1016/s0300-9785\(79\)80079-4](https://doi.org/10.1016/s0300-9785(79)80079-4)
- Noy D, Rachmiel A, Zar K, Emodi O, Nagler RM. Sporadic versus syndromic keratocysts-can we predict treatment outcome? A review of 102 cysts. Oral Dis 2017;23:1058-65. <https://doi.org/10.1111/odi.12687>
- Evans DG, Ladusans EJ, Rimmer S, Burnell LD, Thakker N, Farndon PA. Complications of the naevoid basal cell carcinoma syndrome: results of a population based study. J Med Genet 1993;30:460-4. <https://doi.org/10.1136/jmg.30.6.460>
- Kimonis VE, Goldstein AM, Pastakia B, Yang ML, Kase R, DiGiovanna JJ, et al. Clinical manifestations in 105 persons with nevoid basal cell carcinoma syndrome. Am J Med Genet 1997;69:299-308.
- Myoung H, Hong SP, Hong SD, Lee JI, Lim CY, Choung PH, et al. Odontogenic keratocyst: review of 256 cases for recurrence and clinicopathologic parameters. Oral Surg Oral Med Oral Pathol Oral Radiol Endod 2001;91:328-33. <https://doi.org/10.1067/moe.2001.113109>
- Manfredi M, Vescovi P, Bonanini M, Porter S. Nevoid basal cell carcinoma syndrome: a review of the literature. Int J Oral Maxillofac Surg 2004;33:117-24. <https://doi.org/10.1054/ijom.2003.0435>
- Chapelle KA, Stoelinga PJ, de Wilde PC, Brouns JJ, Voorsmit RA. Rational approach to diagnosis and treatment of ameloblastomas and odontogenic keratocysts. Br J Oral Maxillofac Surg 2004;42:381-90. <https://doi.org/10.1016/j.bjoms.2004.04.005>
- Stoelinga PJ. Long-term follow-up on keratocysts treated according to a defined protocol. Int J Oral Maxillofac Surg 2001;30:14-25. <https://doi.org/10.1054/ijom.2000.0027>
- Chrcanovic BR, Gomez RS. Recurrence probability for keratocystic odontogenic tumors: an analysis of 6427 cases. J Craniomaxillofac Surg 2017;45:244-51. <https://doi.org/10.1016/j.jcms.2016.11.010>

**How to cite this article:** Kim HM, Lim SJ, Cho YC, Sung IY, Son JH. Management of multiple odontogenic keratocysts associated with nevoid basal cell carcinoma syndrome: a case report of 11-year follow-up. J Korean Assoc Oral Maxillofac Surg 2022;48:386-389. <https://doi.org/10.5125/jkaoms.2022.48.6.386>